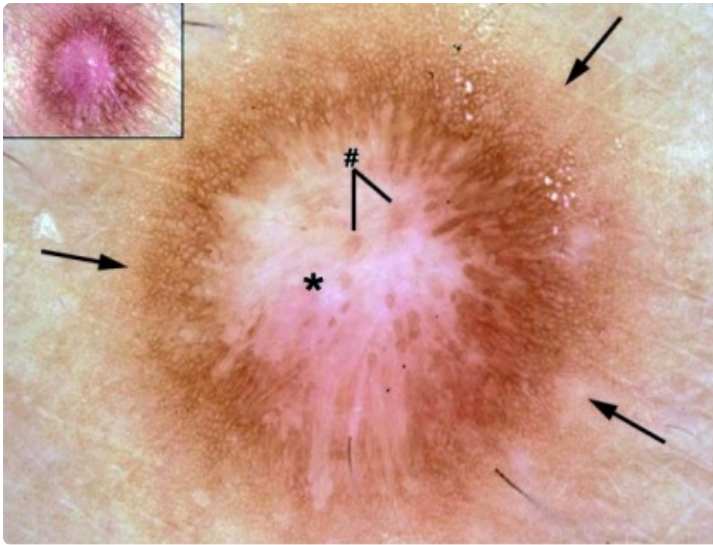




**Fig. V.2.1.** A central white scar-like patch (*asterisk*) surrounded by a delicate pigmented network (*arrow*). Some brown globules are present in the central area of the dermatofibroma (#).

Seborrheic Keratosis Dermatology Center Of Idaho The appearance of seborrheic keratoses can differ widely. One of the most common structure is rough, with a rough, grainy surface that collapses easily. They normally resemble they have actually been stuck onto the skin.

## How to avoid seborrheic keratosis from forming?

There is no well-known means to avoid seborrheic keratoses, as they tend to increase with age and might be hereditary. Regular skin checks can assist monitor any kind of brand-new growths.



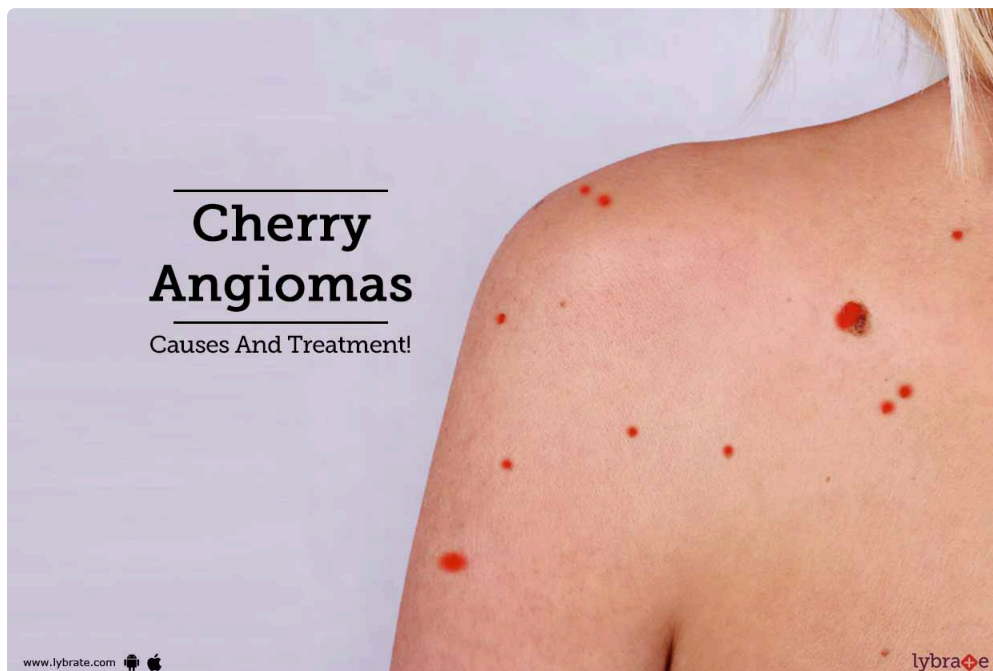

## Those In Jeopardy

- They often have a stuck-on look, as if they are glued onto the skin.
- A skin specialist is a clinical doctor who specializes in treating the skin, hair, and nails.
- Such a growth must be biopsied (gotten rid of and studied under a microscope) to determine if it is cancerous or not.

- In terms of symptoms, clients with seborrheic keratoses may experience hyperpigmentation and development in the influenced areas
- Seborrheic keratosis may be benign (noncancerous), but these brown, tan, frequently large growths can trigger considerable cosmetic pain.

While it is normally harmless and non-cancerous, these growths can be bothersome and affect one's self-esteem. Understanding the signs, creates, threats, medical diagnosis, offered therapies, and diagnosis for seborrheic keratosis is essential for managing this problem efficiently. Our Missouri Baptist dermatologists will thoroughly evaluate the affected area for sores and other symptoms and signs of seborrheic keratosis.

## **Actinic Keratosis**

While some over-the-counter services can assist treat seborrheic keratosis, they're not as secure and efficient as specialist treatments. Since the moment, there are no chances to avoid the development of seborrheic keratosis. You can arrange a consultation to have your seborrheic keratoses examined by our Dual Board-Certified Skin Doctor or Dermatology Providers in one of our Northeast Georgia locations. That's why any brand-new, changing, bleeding, or uncommon skin sore need to be assessed by a healthcare expert. People can tell that they have seborrheic keratoses when they observe bumps that are either rounded or oval fit. These growths can either be flat or domed, and in many cases, they can be up to an inch in size. Having numerous seborrheic keratoses prevails, particularly as you age. Seborrheic keratosis sores can be round or oval and may have well-defined boundaries. They generally appear raised from the skin surface. Purpose and positioning of servicesUbie Doctor's Note is a solution for informative purposes. The provision of details by doctors, physician, and so on is not a clinical treatment. If medical therapy <https://lipofreeze2u.co.uk/> is needed, please consult your medical professional or medical organization. Treatment might be recommended if the growth is huge or quickly irritated by garments or jewelry. Occasionally, a SK is treated because the client considers it undesirable. In these last two situations, there are a couple of therapy options. Seborrheic keratosis often tends to impact middle-aged and senior people. After 50 years old, individuals can anticipate seborrheic keratoses to appear at some point.