



Dermatofibroma: Typically Just An Aesthetic Issue: Dermatology And Skin Surgery Center One method that can utilized to set apart dermatofibromas from other condition processes is to apply lateral stress to the lesion. A dermatofibroma will certainly display the dimple sign (likewise known as Fitzpatrick's indication)-- a central clinical depression will show up with lateral pressure. These small, flesh-colored cavities under your skin are full of keratin-- a soft, cheese-like protein. The slow-growing bumps develop when a hair roots or oil gland is blocked or damaged. Most skin cysts are benign (not cancer) and will not need treatment unless they hurt, leakage, or trouble you. Yet it's finest to have a doctor inspect them to eliminate an extra significant problem, especially if they obtain red, uncomfortable, or swollen. Hemosiderotic DF (additionally referred to as sclerosing hemangioma) positions a diagnostic challenge because of its resemblance to vascular tumors or melanomas on dermatoscopy.

Dermatofibroma Elimination Cream: What's Realistic And What's Advertising And Marketing

- In some uncommon situations, normally in individuals with modified or autoimmune phenomena, multiple nodules occur, specifically, 15 or even more.
- Nonetheless, if it's triggering pain, discomfort, or you do not such as the method it looks, therapy choices are available.
- If medical treatment is called for, please consult your doctor or clinical establishment.

Often, if the diagnosis is not particular, a portion of the lesion may be removed for cells analysis (biopsy).

Dermatofibroma is a <https://lipofreeze2u.co.uk/> tiny, round blemish that might appear brownish, red or purple in color. Typically, the growth looks reddish initially however modifications to brownish. Also called a superficial benign fibrous histiocytoma, a dermatofibroma typically is explained by individuals as a hard mole. Formed like a dome, they can be dark brownish or a lot more gently pigmented colors such as pink or red, which is what causes them to be mistaken for other usual skin problem.

Rsvp For Eye Therapies In-person Lunch & Discover

Exposure to UV light can get worse scars, for that reason it is essential to protect the location from the sunlight. A dermatofibroma is a skin tumor composed of oblong cells showing up comparable to histiocytes or pin cells. For this reason it is also called a common fibrous histiocytoma in one of the most frequently observed kind.

Treatment is not often necessary for dermatofibromas, as some vanish with time. Nevertheless, if therapy or elimination is essential or wanted, there are a few ways that it can be done.

Lumps And Bumps: What's On My Skin?

The sore is gotten rid of under local anaesthetic, and the injury is closed with stitches. For lots of people, the best choice is no energetic therapy. If the lesion is regular and not troubling you, leaving it alone prevents the danger of scarring. Aneurysmal fibrous histiocytoma appears as a bluish-brown limb blemish, sometimes growing rapidly as a result of hemorrhage right into the lump. The epithelioid histiocytoma is somewhat extra usual in men, and seems a red polypoid development on a limb, resembling a pyogenic granuloma oftentimes. In some clients, a history of regional injury is present, normally minor, such as an insect bite.

Will a dermatofibroma vanish on its own?

Dermatofibromas usually do not vanish on their own. They tend to persist for many years and may even last a lifetime. However, they generally do not create any type of illness and frequently do not need therapy unless they're irritating.



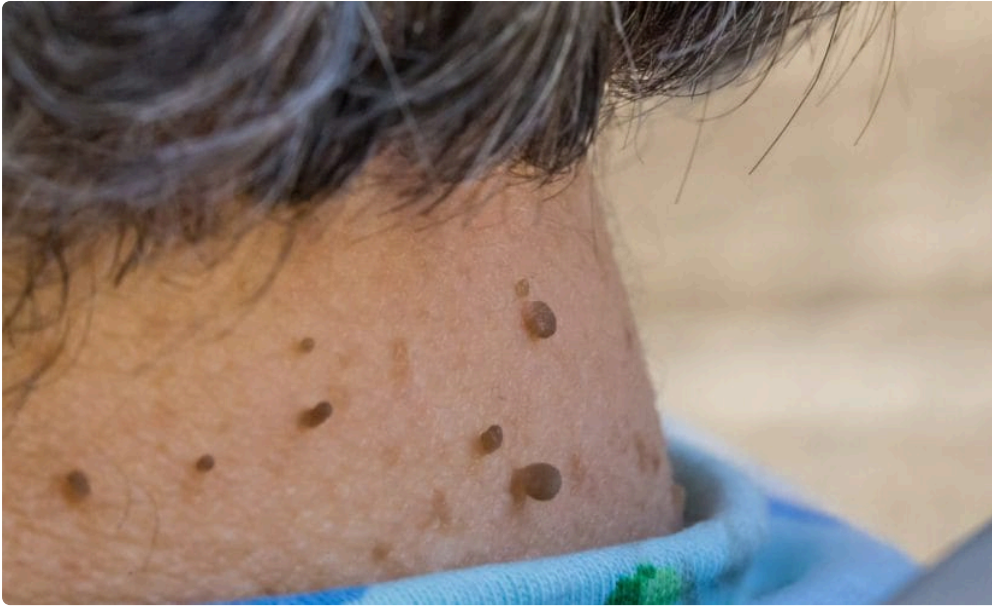

Fairview Dermatology has the best dermatologist and team that my partner and I have actually ever collaborated with. From the first day Dr. Hudson has always seen to it to invest high quality time with us, never rushing, addressing any type of and all of our concerns, making us feel very comfortable and well educated at each browse through. His personnel is likewise really supportive, knowledgeable, and recognizing whenever we have needed assistance. Dr. Hudson likes what he does, and it reveals the minute he strolls in the space. Getting them checked ensures you do not forget the rare ones that aren't. If you instantly establish lots of brand-new dermatofibromas, your doctor may advise added analysis to dismiss underlying reasons. There was no history of preceding trauma or insect bite in the area of the sore. Our testimonial is constricted by the restricted literary works on DFs. Additionally, the difference in between various histologic variations continues to be challenging as a result of overlapping features and the lack of a generally approved category system. In addition, while many cases of DFs are benign, uncommon cases of in your area hostile or frequent sores require more examination to determine optimum administration techniques. We do not know why individuals grow dermatofibromas, although it has been confirmed that they are not genetic. Some might be caused by insect attacks or various other little injuries.